



Reason Ulceration  
Outcome Not viewed, Patent

## Right

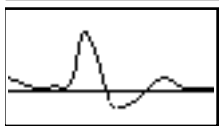

Good

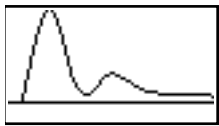

Good

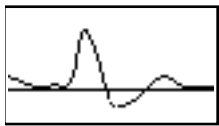

Good



Good



Good



Good



Good

## Brachial

## Common Femoral

## High Thigh

## Low Thigh

## Popliteal

## High Calf

## Peroneal

## Anterior Tibial

## Posterior Tibial

## Dorsalis Pedis

## Toe Pressure

## Post Exercise

## Left

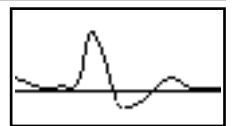

Good

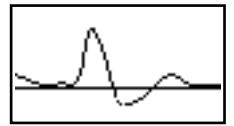

Good

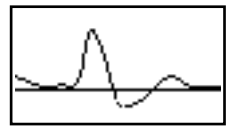

Good



Good



Good



Good



Good

## Notes

## BILATERAL LOWER LIMB ARTERIAL PRESSURES &amp; WAVEFORMS ASSESSMENT

\*Challenging assessment due to patient bodily habitus\*

\*Unable to fully assess the calf vessels due to bandaging for infected ulcers\*

## RIGHT:

Good triphasic and mono/triphasic waveforms in the right common femoral, popliteal and posterior tibial arteries.

Assessed by Ranit Shail, MCVS

Printed on 25/07/2024 at 9:44 am

Checked by

**N Syed**

Reference

Accession **04776398**

Patient **Jeffrey Lepp**  
D.O.B. **28/11/1960**

NHS No  
Patient Ref **k15530**

**LEFT:**

Good triphasic waveforms in the left common femoral, popliteal, posterior tibial and dorsalis pedis arteries.

Unable to perform ABPI assessment due to infected ulcers and bandaging in the calf .

**CONCLUSION:** Waveforms suggestive of no significant arterial disease identified in the right and left lower limbs from this assessment.

Assessed by **Ranit Shail, MCVS**

Printed on 25/07/2024 at 9:44 am

Checked by \_\_\_\_\_

**Please note, this is a technical report to be interpreted by a medical professional. If you are a patient reading the report and require further help, please discuss the report with the person who referred you for the examination.**